102

A

別冊

No. 1 A (A 問題26)



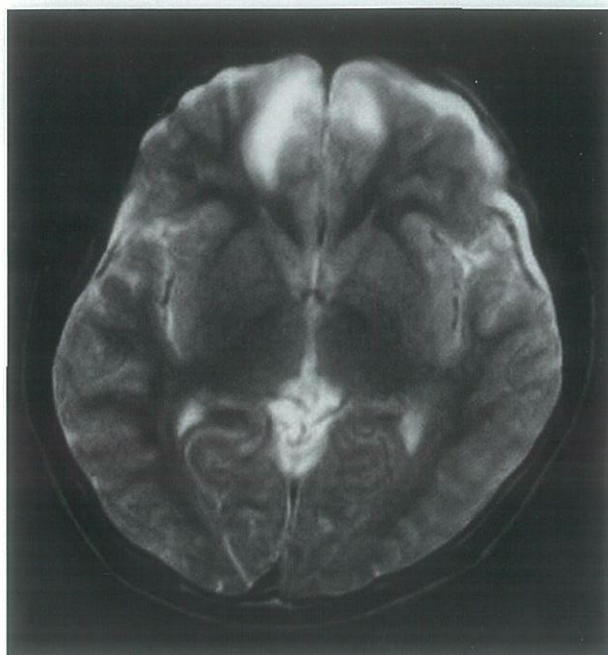

No. 1 B (A 問題26)



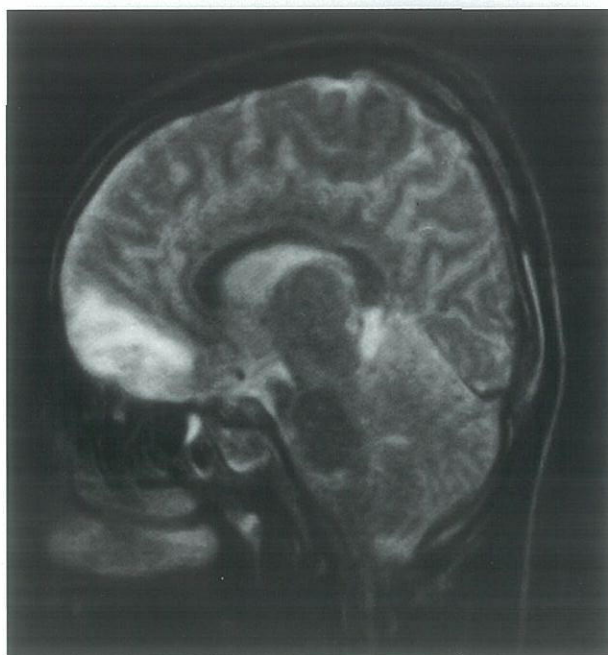

No. 2 A (A 問題33)



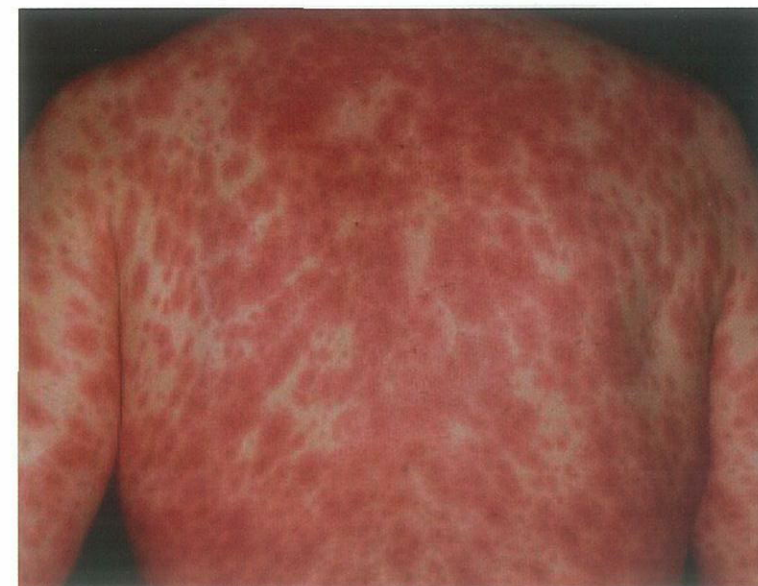

No. 2 B (A 問題33)









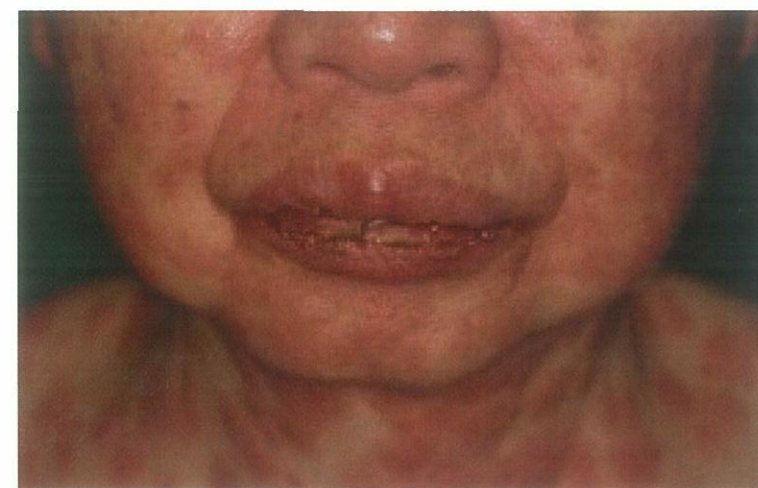

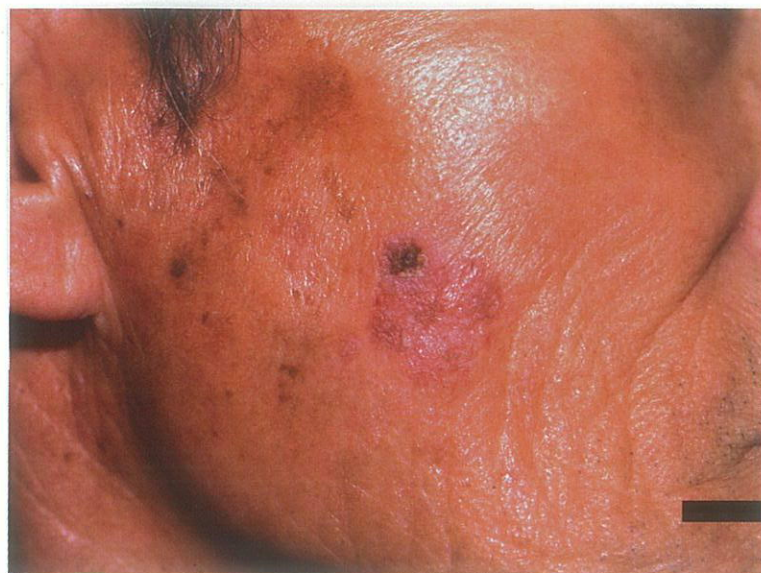

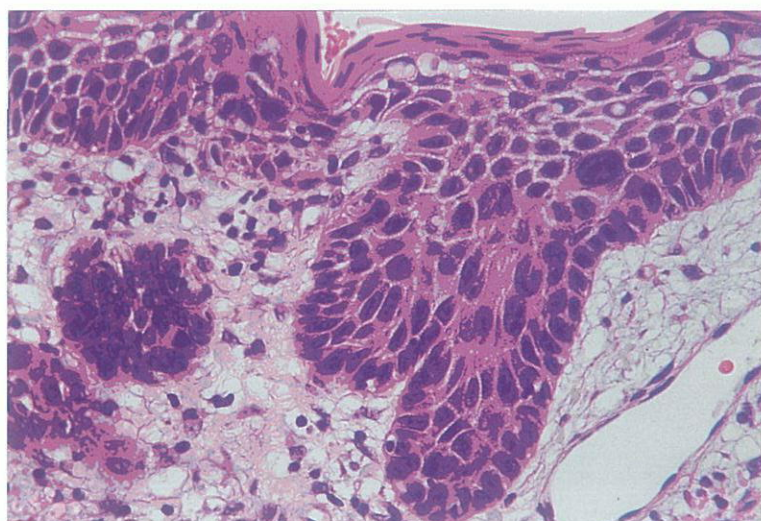

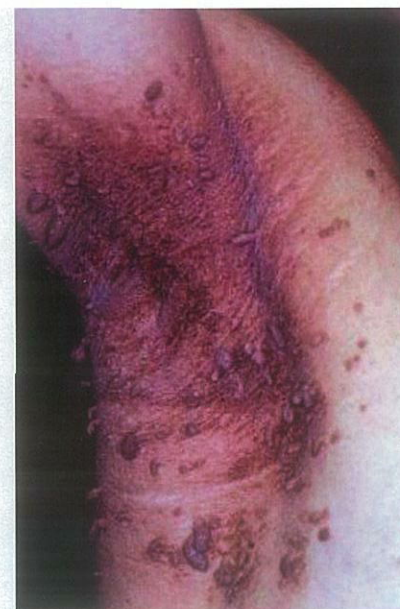

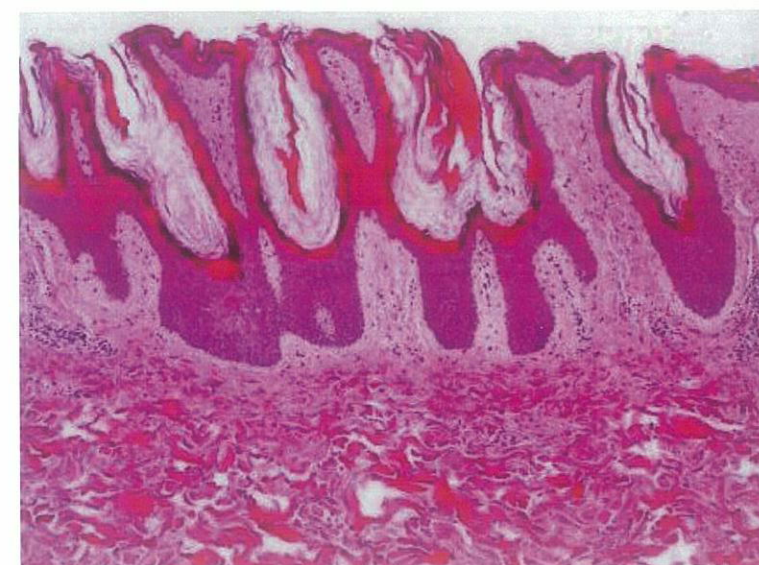

No. 5

(A 問題36)



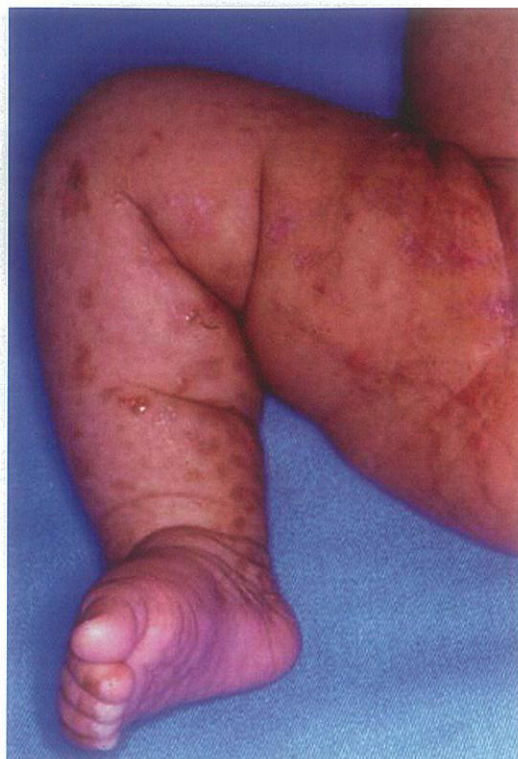

No. 6

(A 問題38)





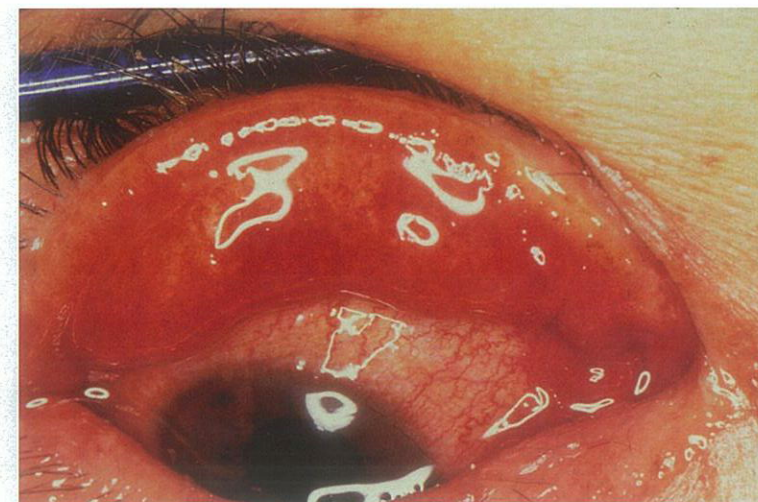

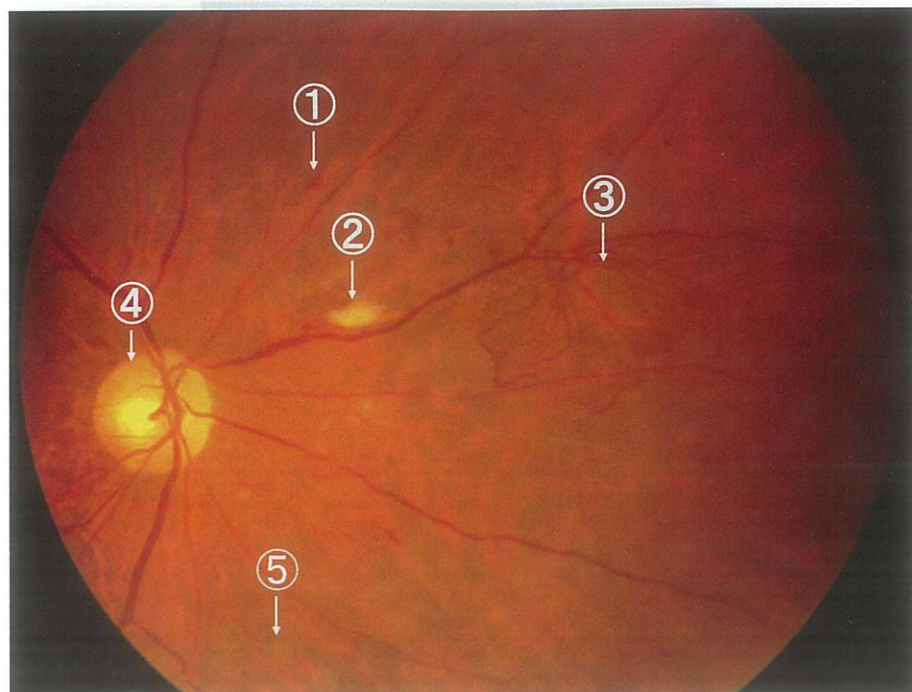

右 眼



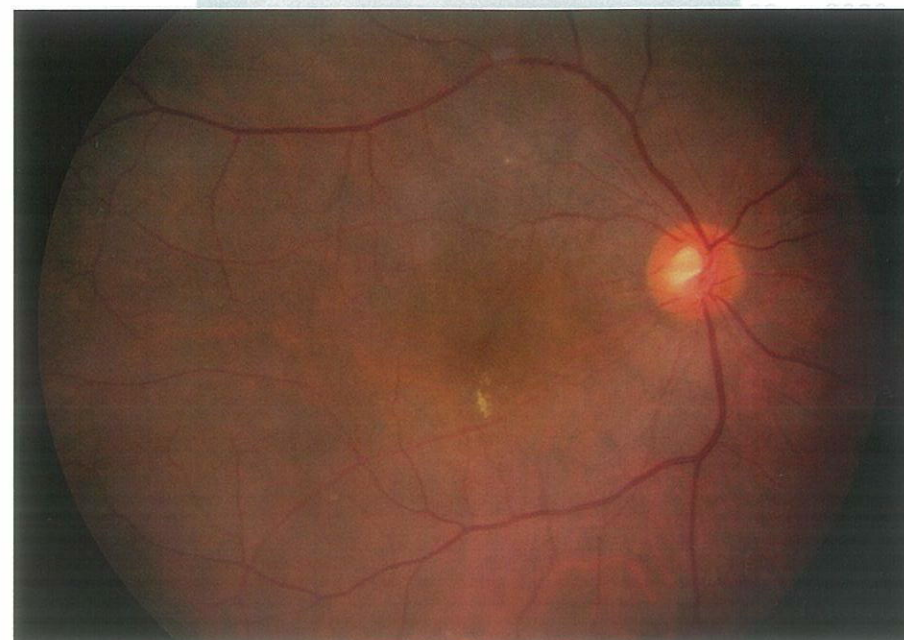

左 眼





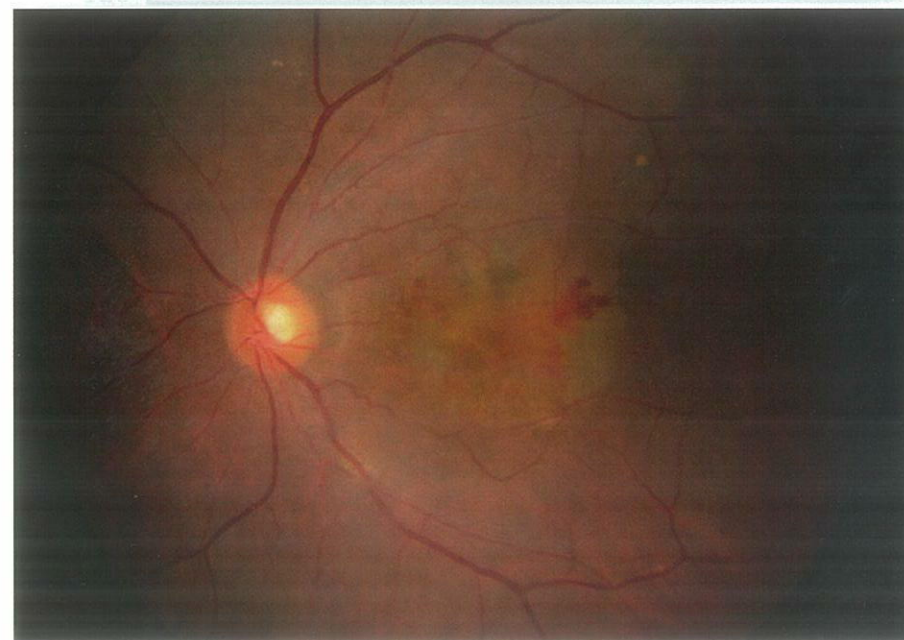

No. 9

(A 問題41)



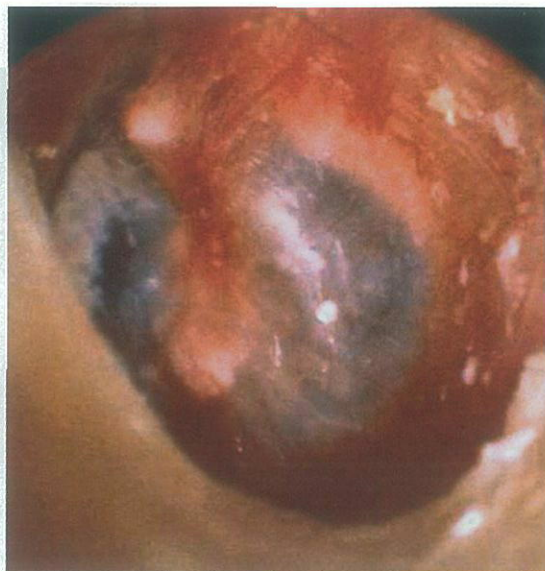

No. 10

(A 問題42)



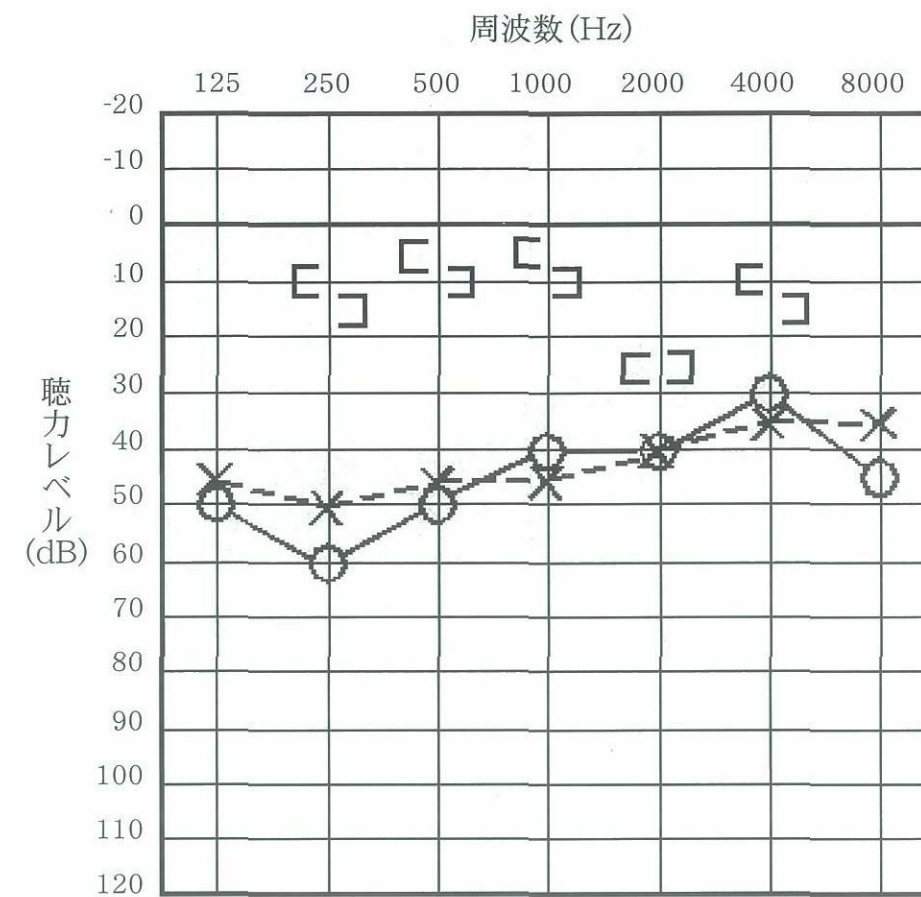

No. 11

(A 問題43)



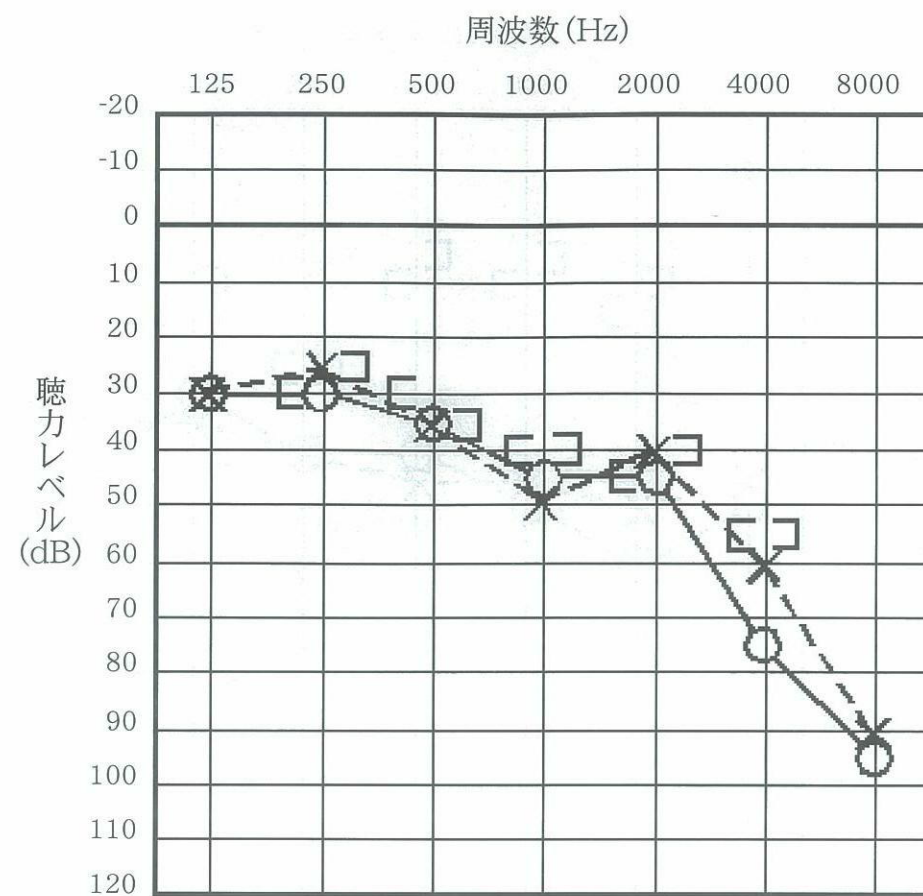

No. 12

(A 問題44)





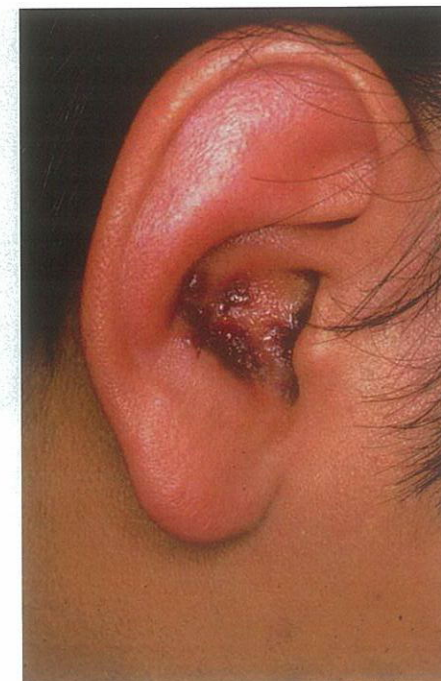

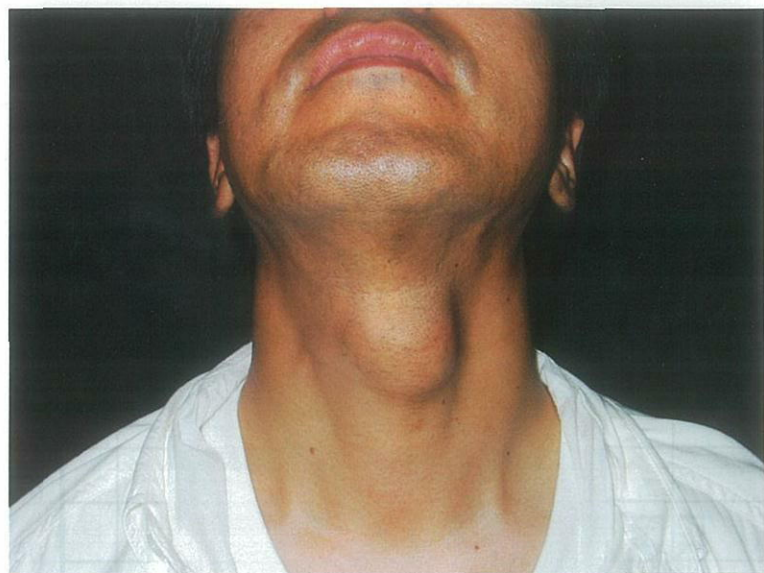

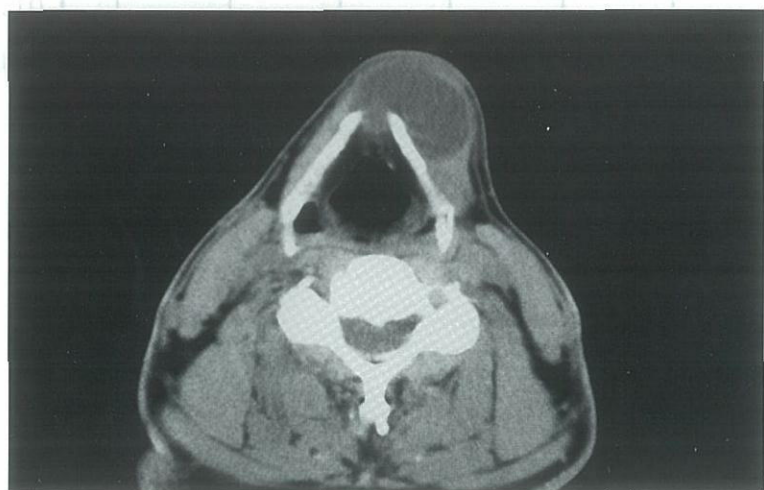

余 白



No. 14 A

(A 問題46)



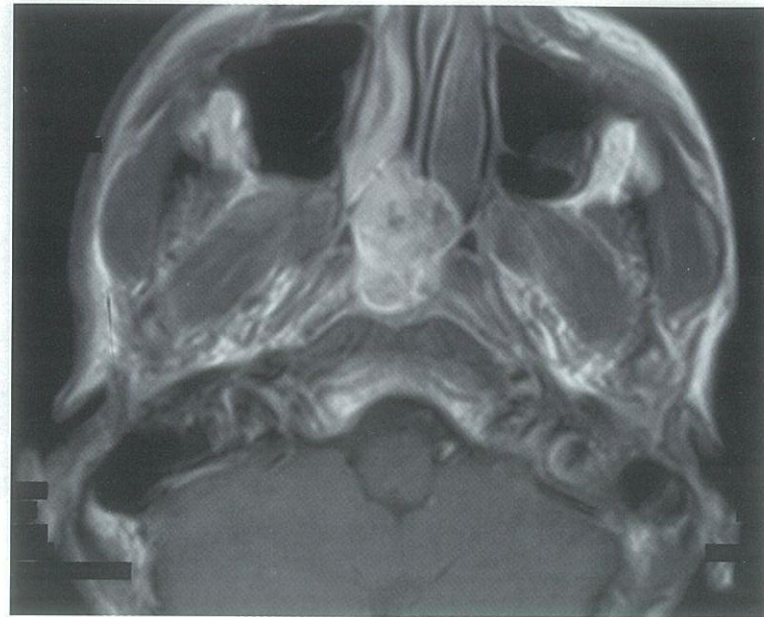

No. 14 B

(A 問題46)



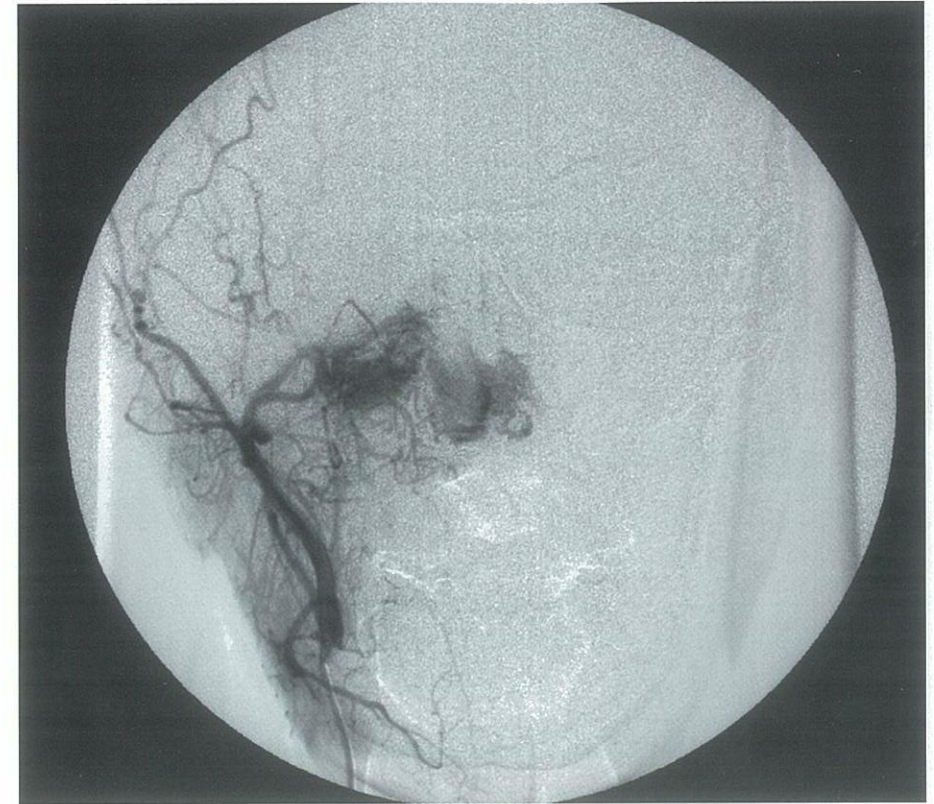

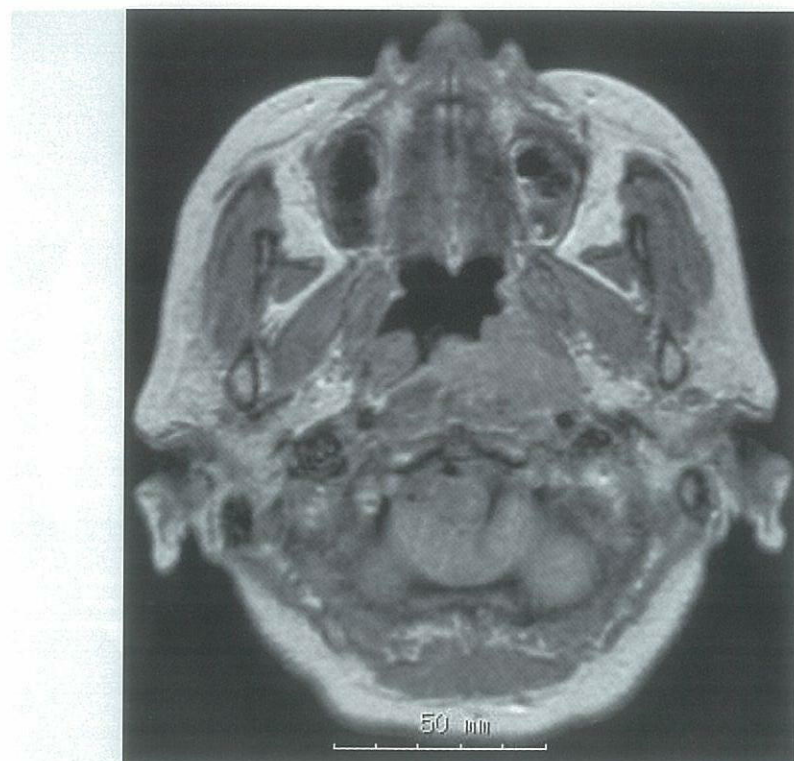

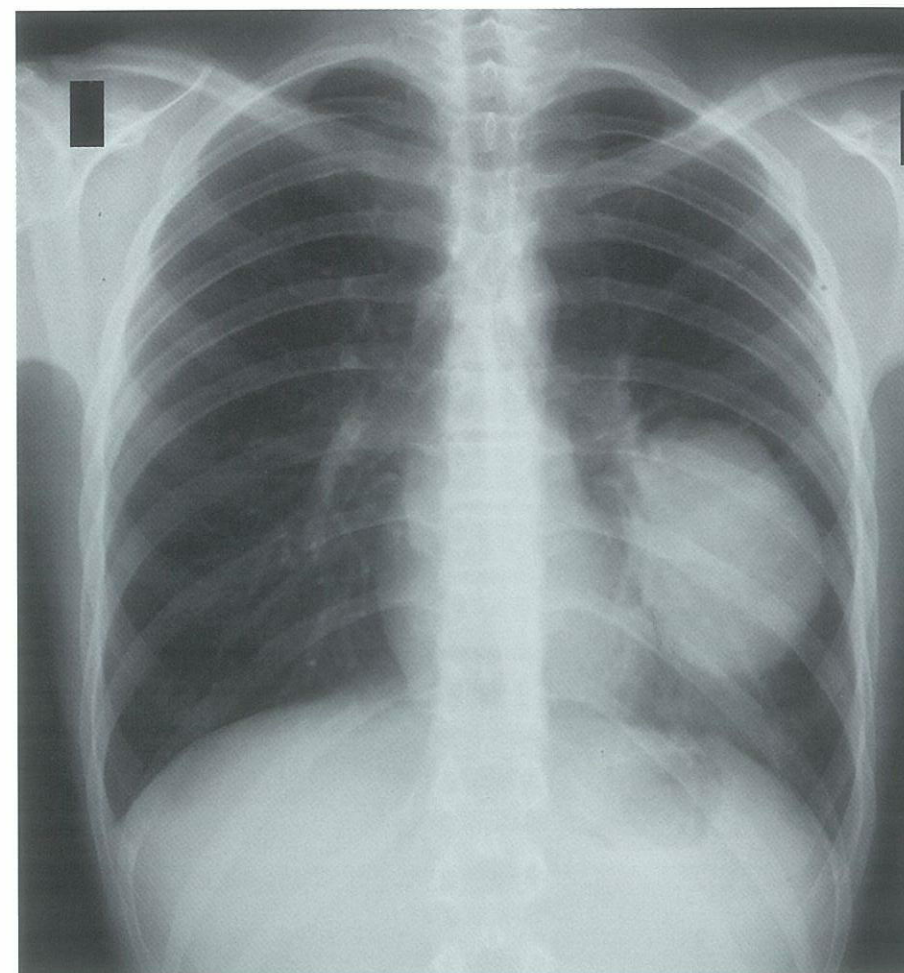

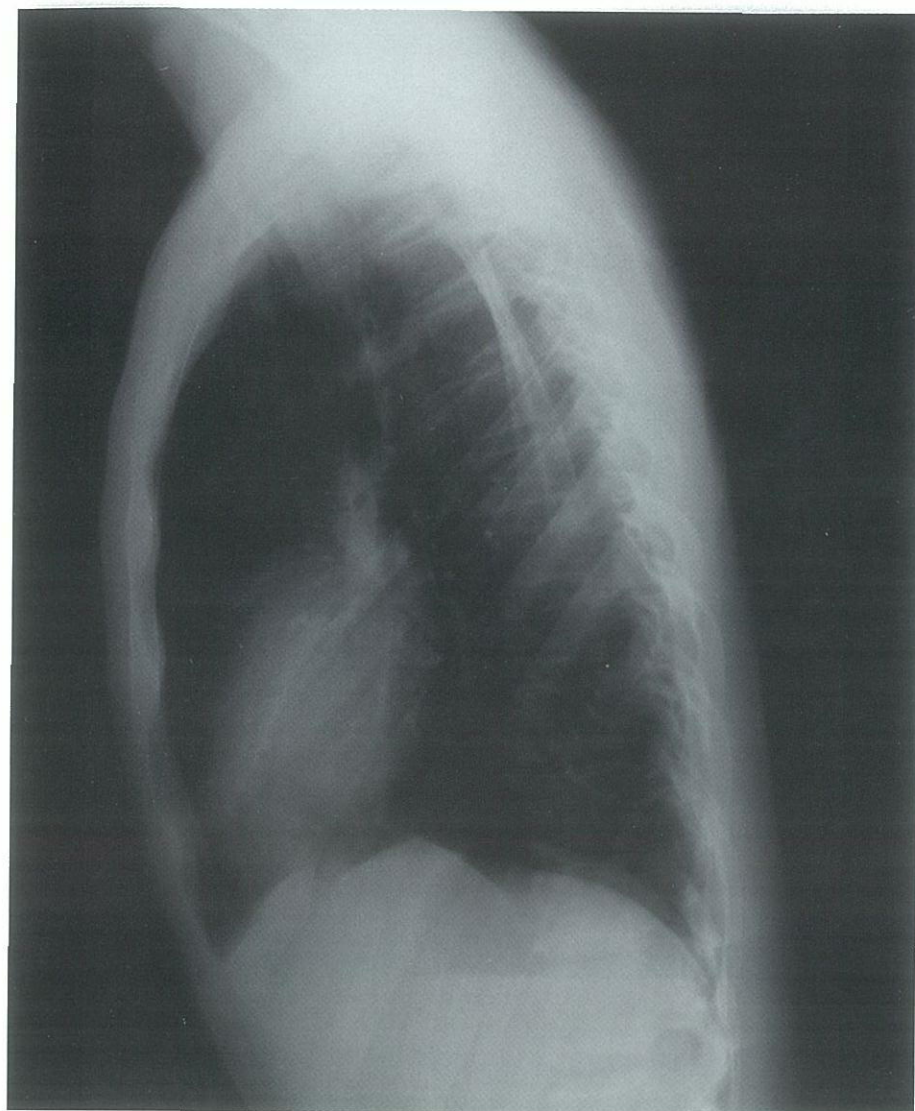

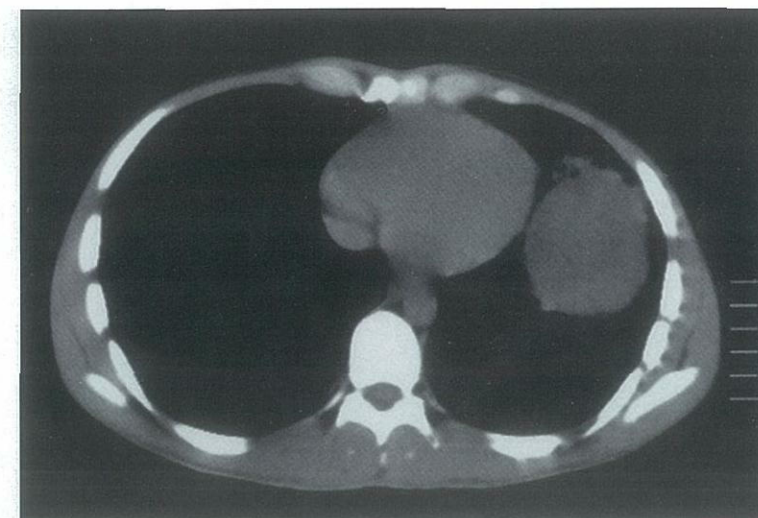

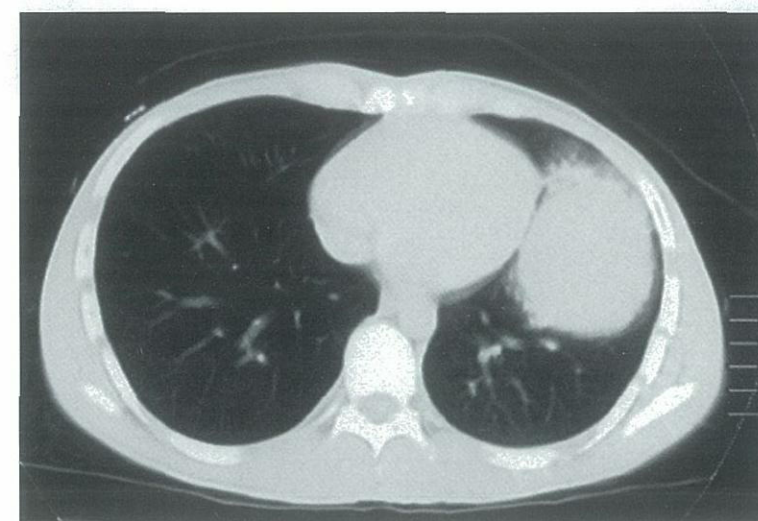

No. 17 A

(A 問題50)

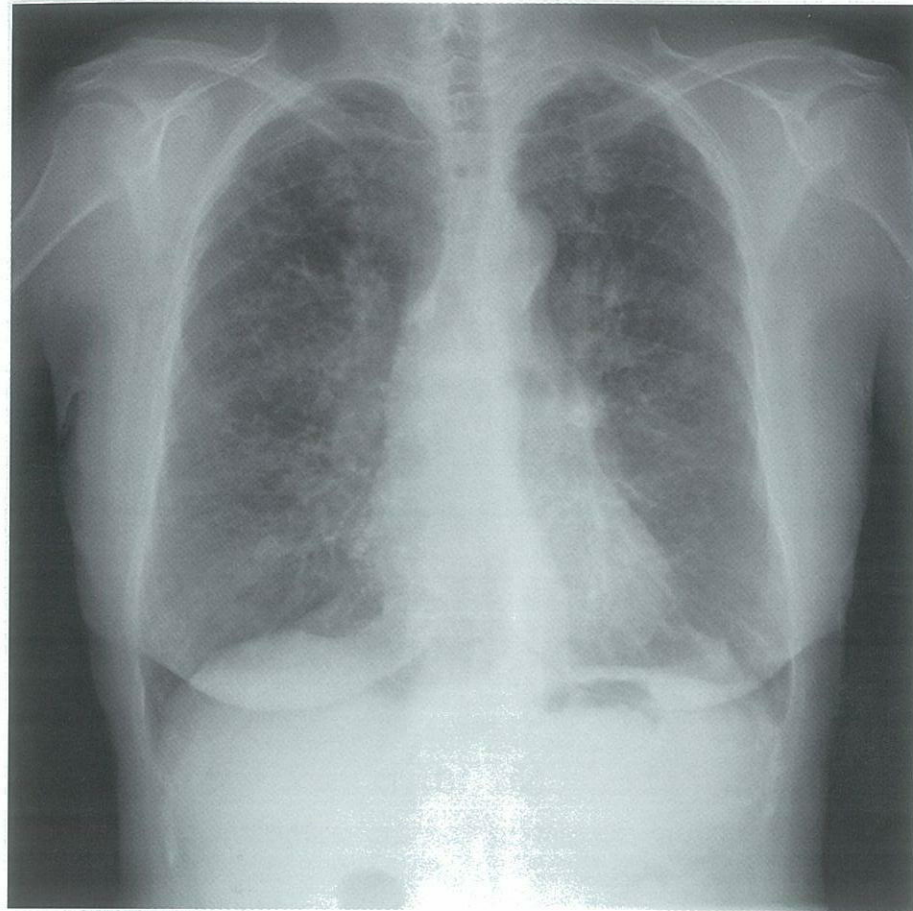

No. 17 B

(A 問題50)

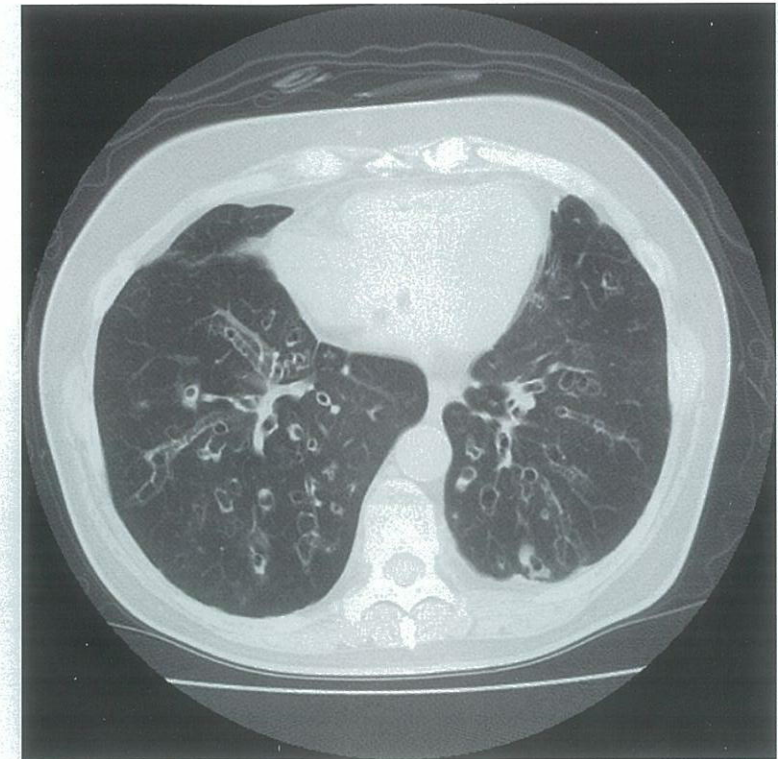

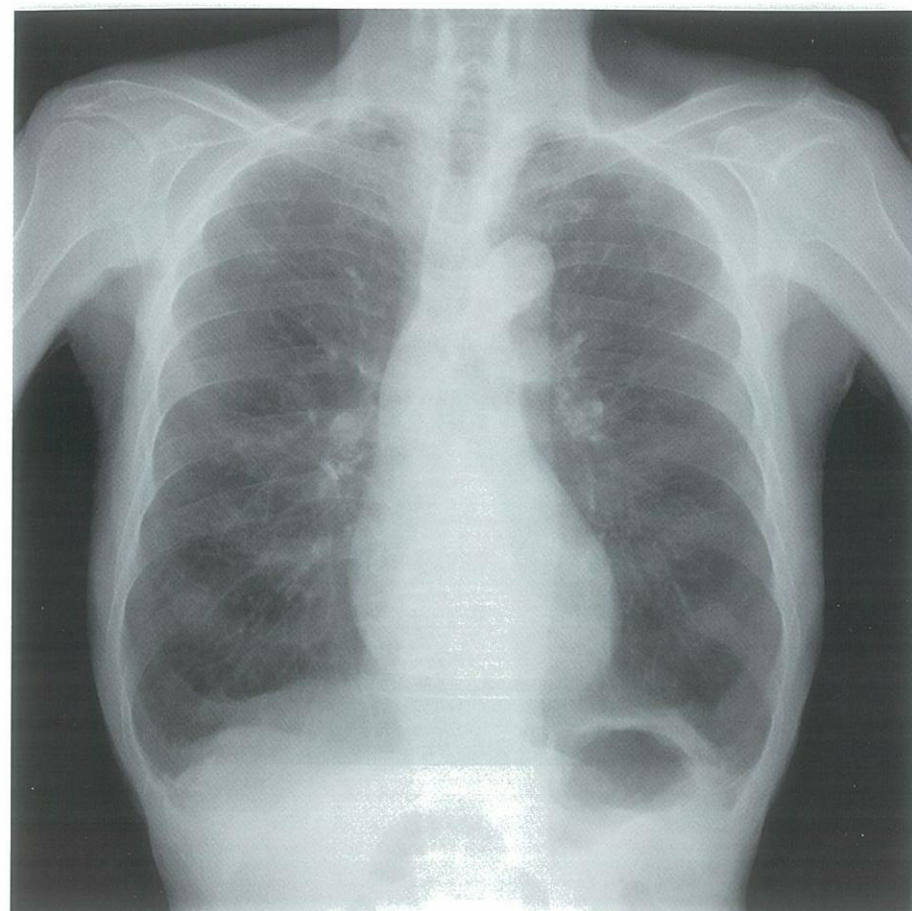

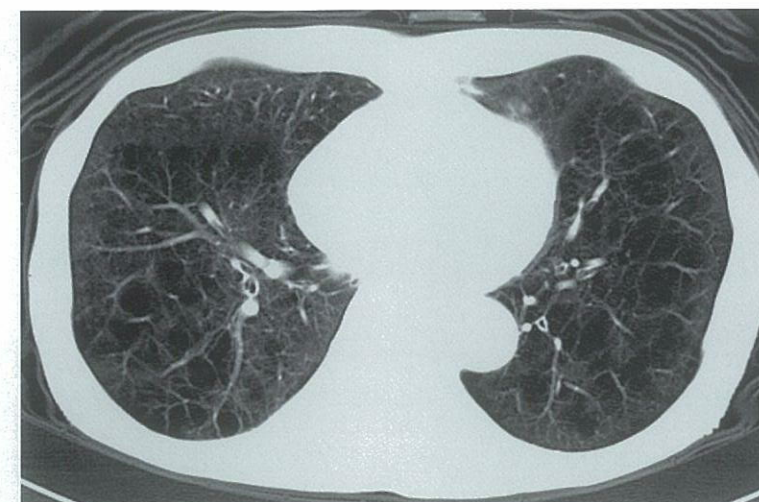

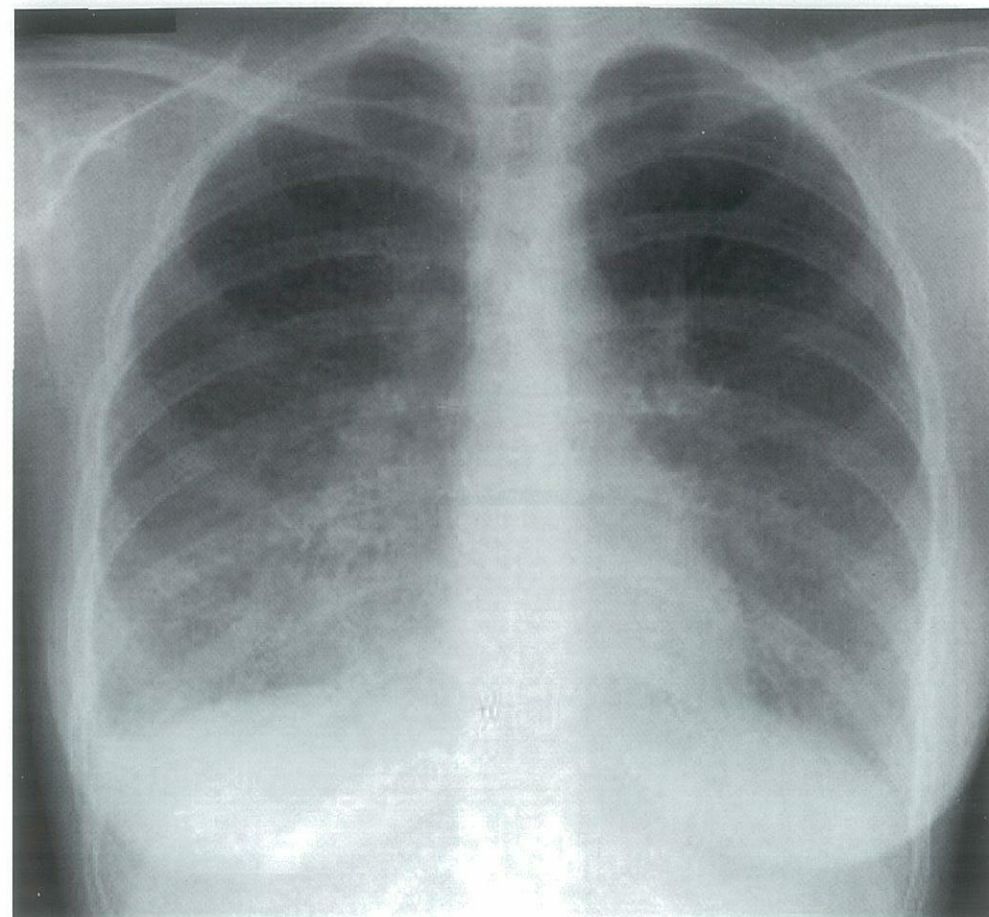

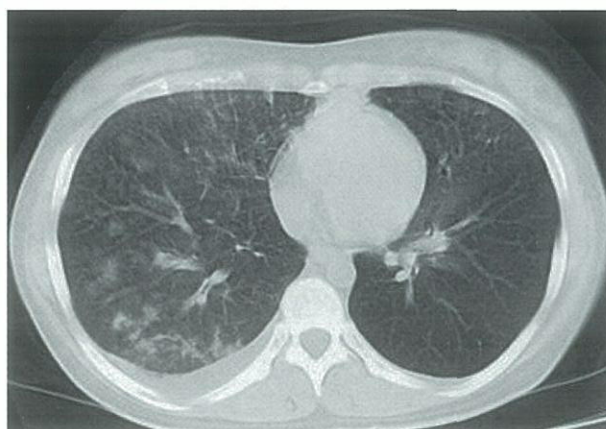

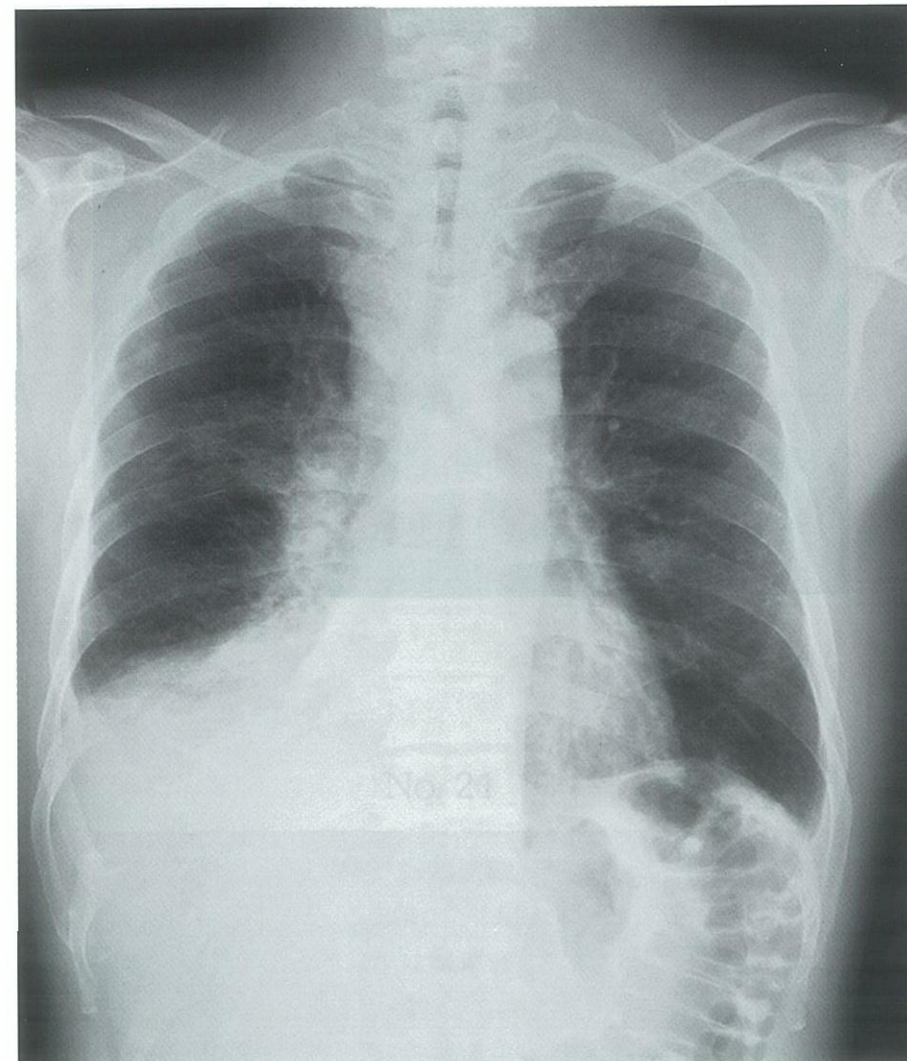

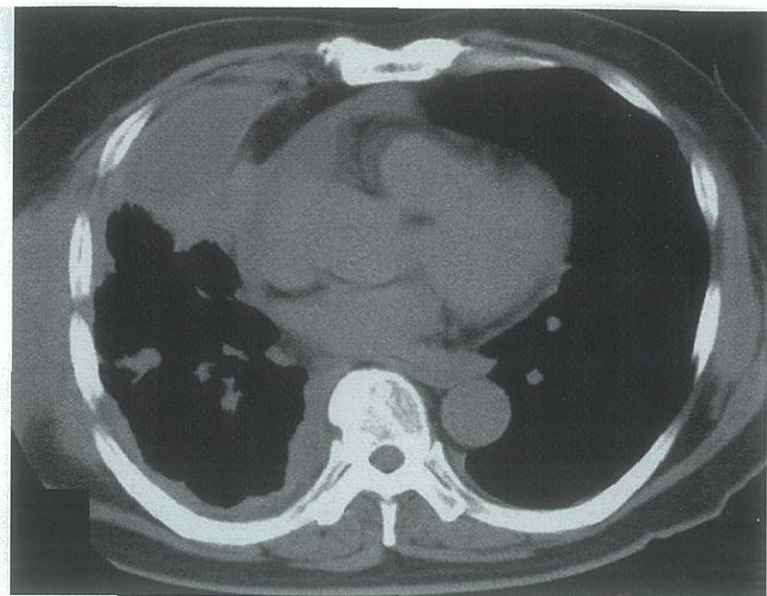

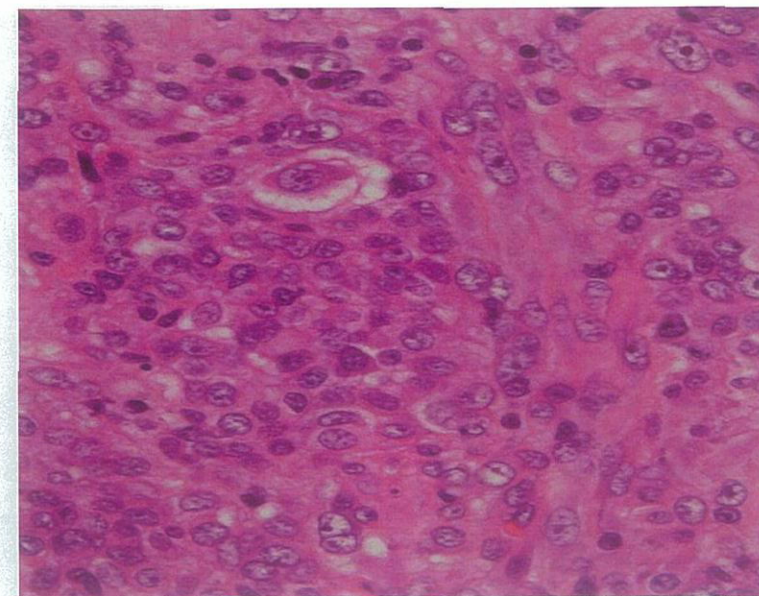

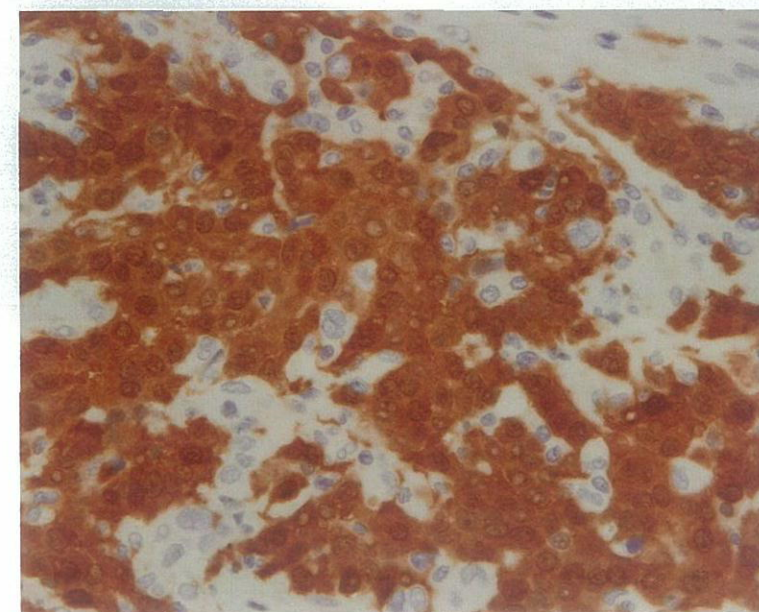

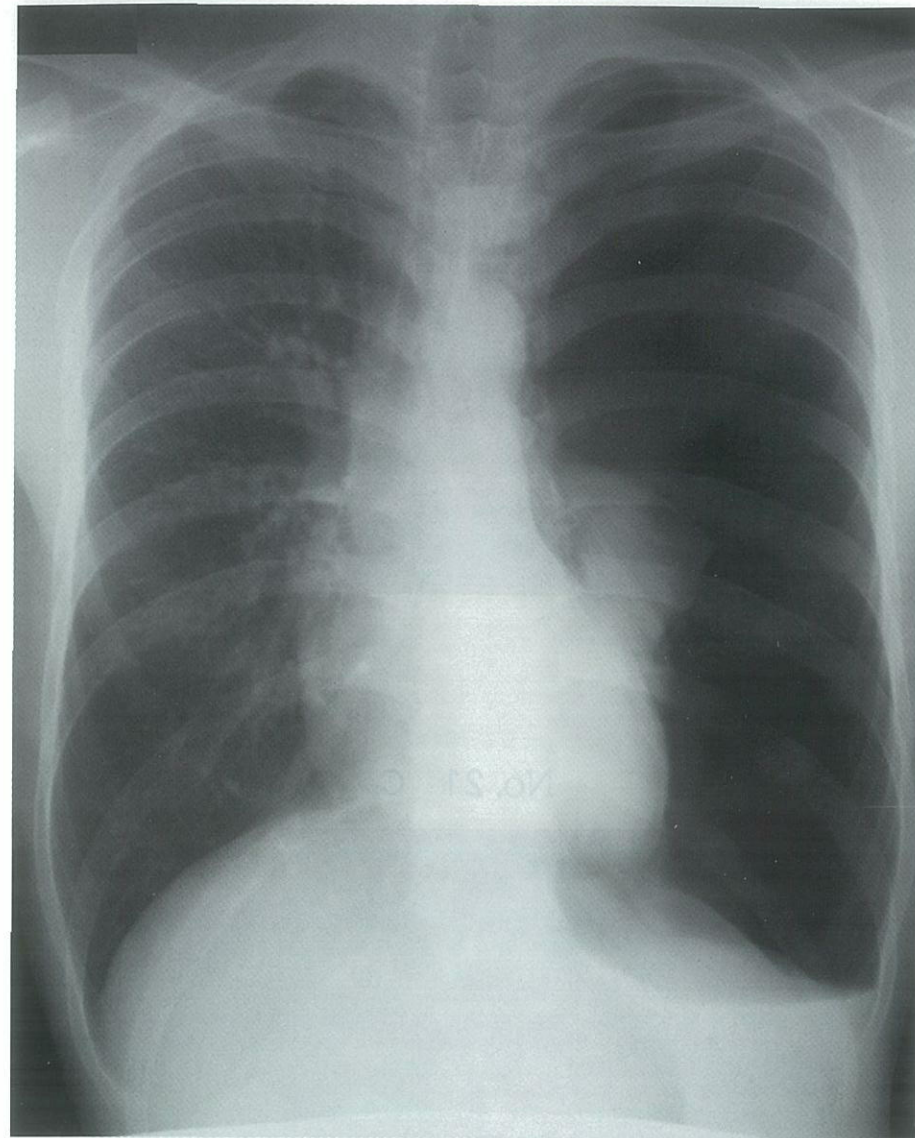

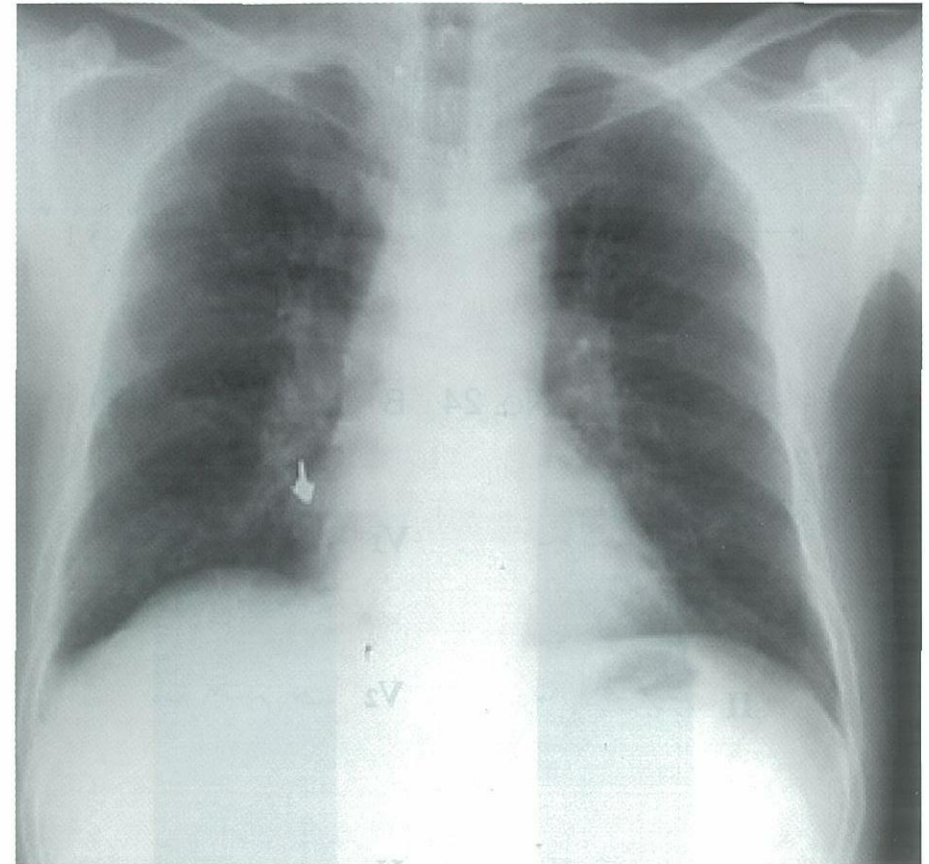

No. 24 A

(A 問題58)



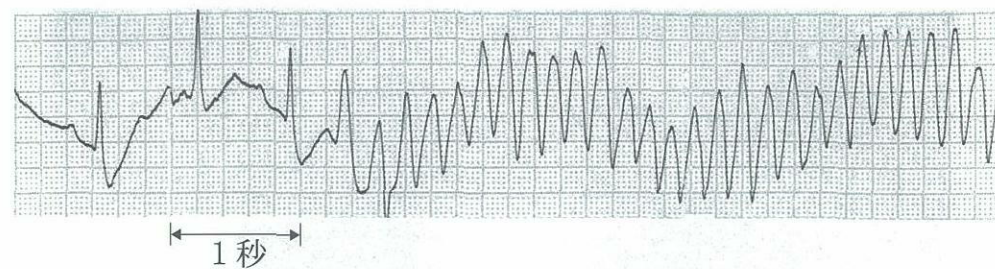

No. 24 B

(A 問題58)



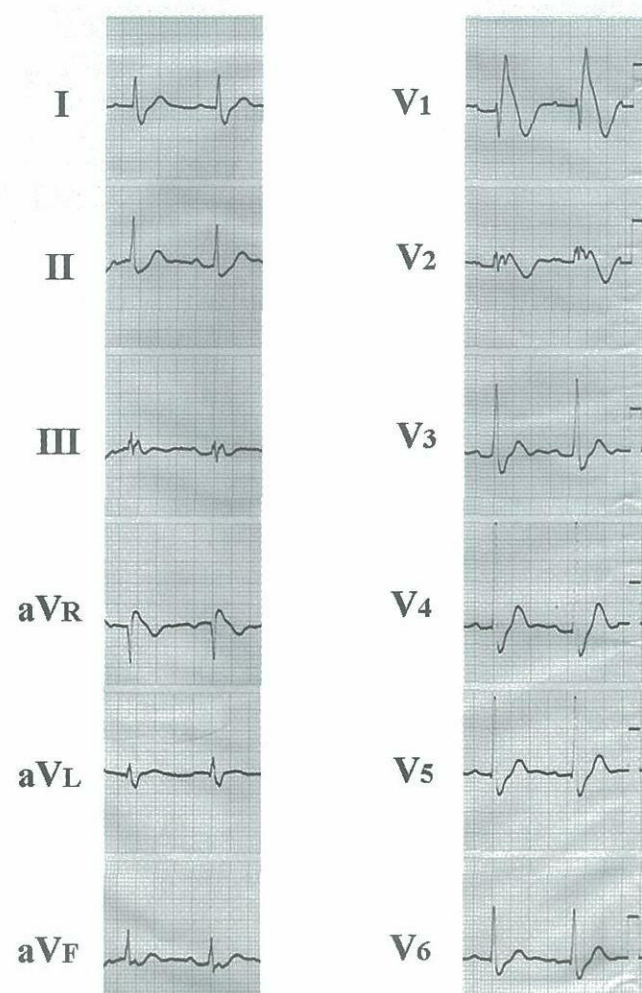

No. 25

(A 問題59)





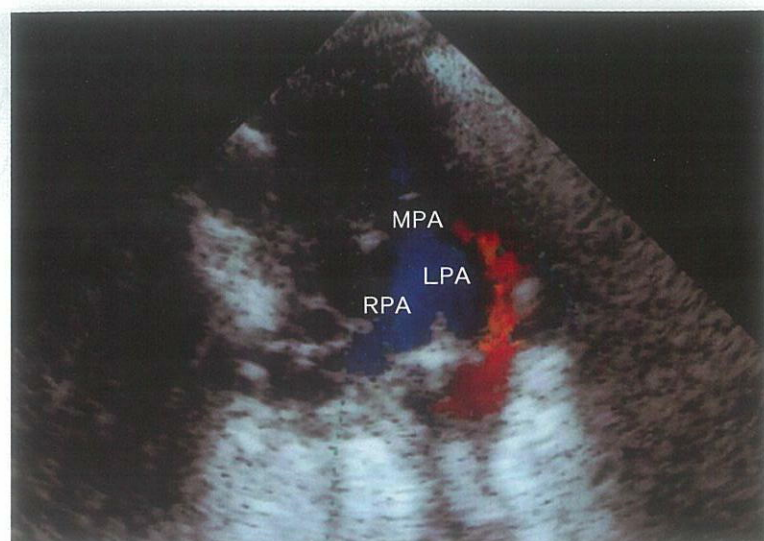

MPA : 主肺動脈

RPA : 右肺動脈

LPA : 左肺動脈